FIG. 1



Case	Age	Sex	Occupation	Duration of illness	Site of lesion	Pathological changes	Microscopic findings	Diagnosis
1	45	Male	Farmer	10 years	Brain	Chronic	Microscopic findings	Chronic
2	55	Female	Housewife	5 years	Brain	Chronic	Microscopic findings	Chronic
3	65	Male	Teacher	15 years	Brain	Chronic	Microscopic findings	Chronic
4	75	Female	Retiree	20 years	Brain	Chronic	Microscopic findings	Chronic
5	85	Male	Farmer	25 years	Brain	Chronic	Microscopic findings	Chronic
6	95	Female	Housewife	30 years	Brain	Chronic	Microscopic findings	Chronic

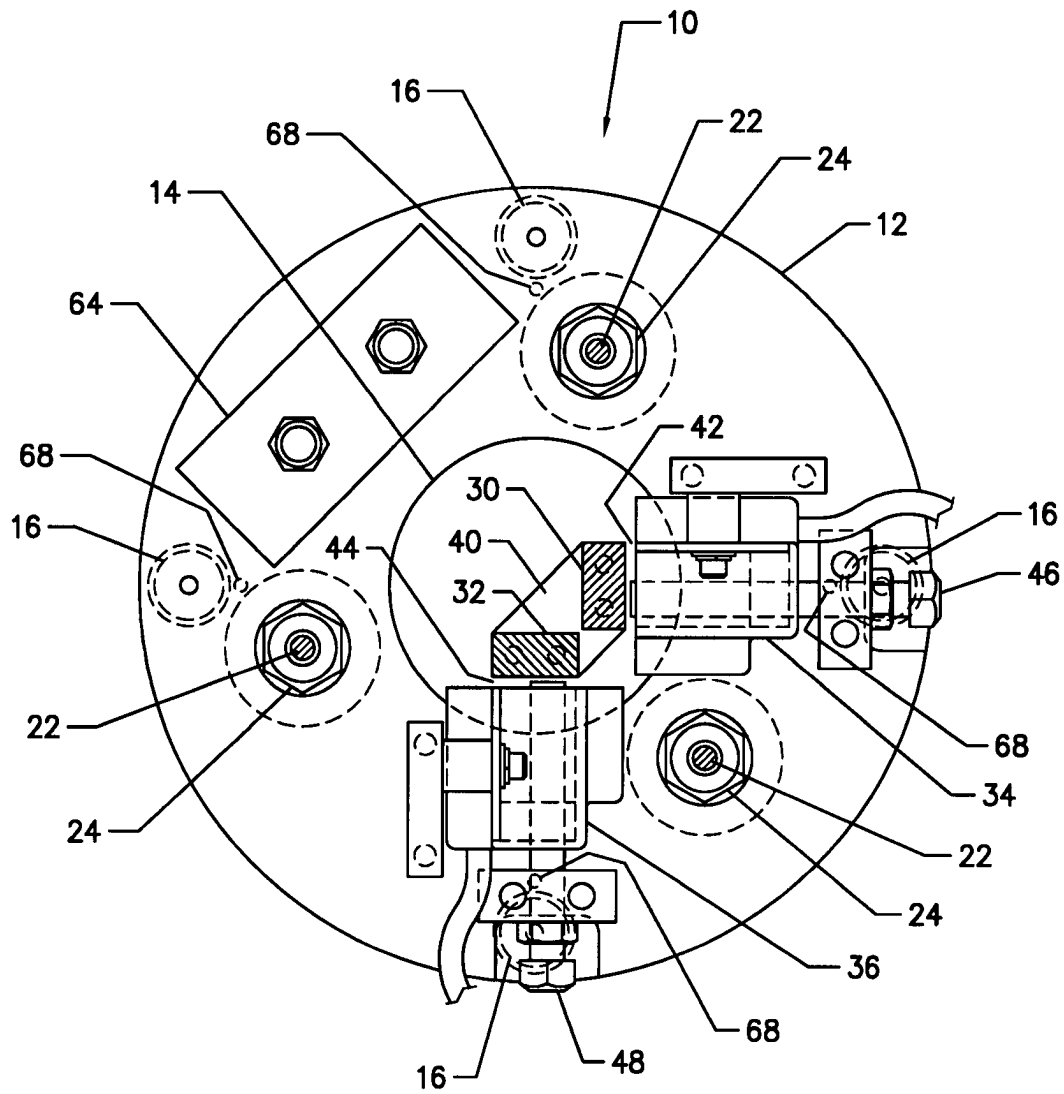

FIG. 3

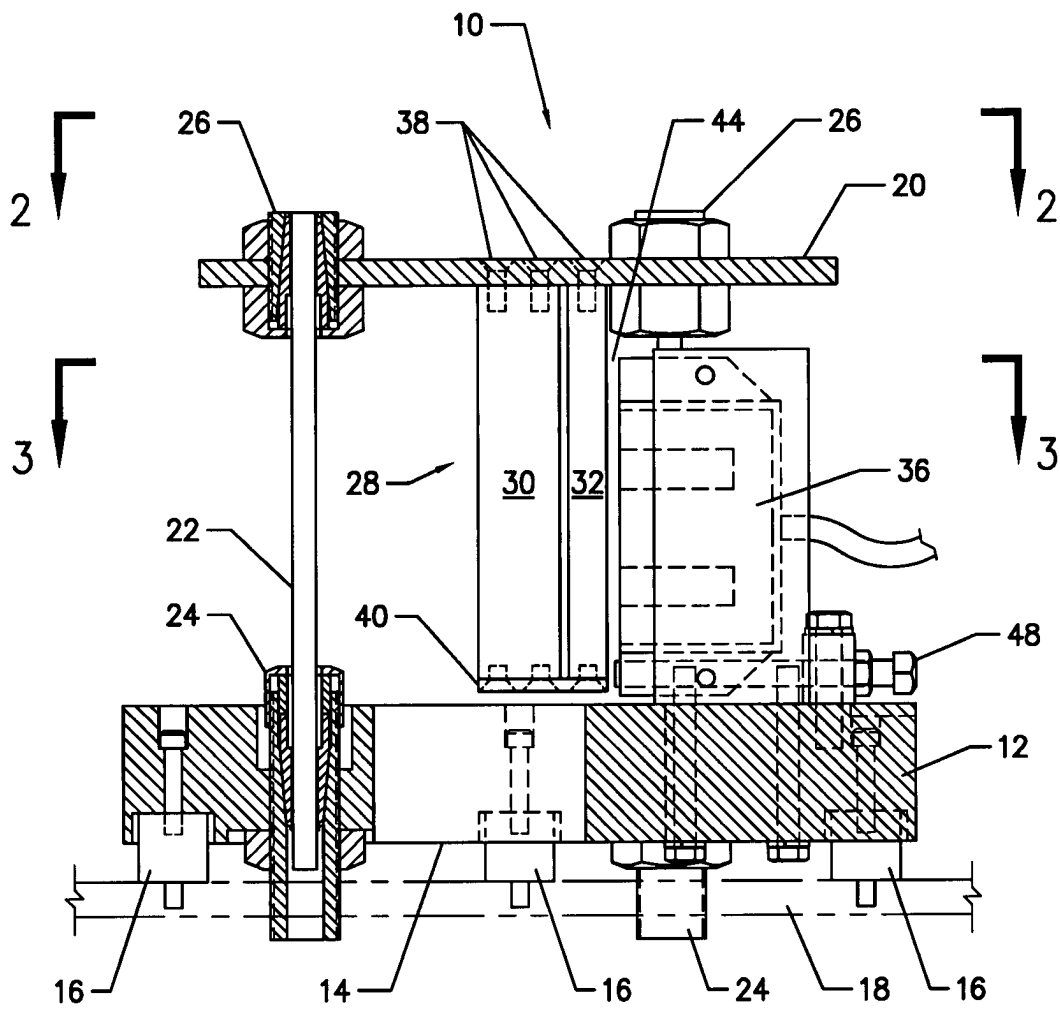

FIG. 4

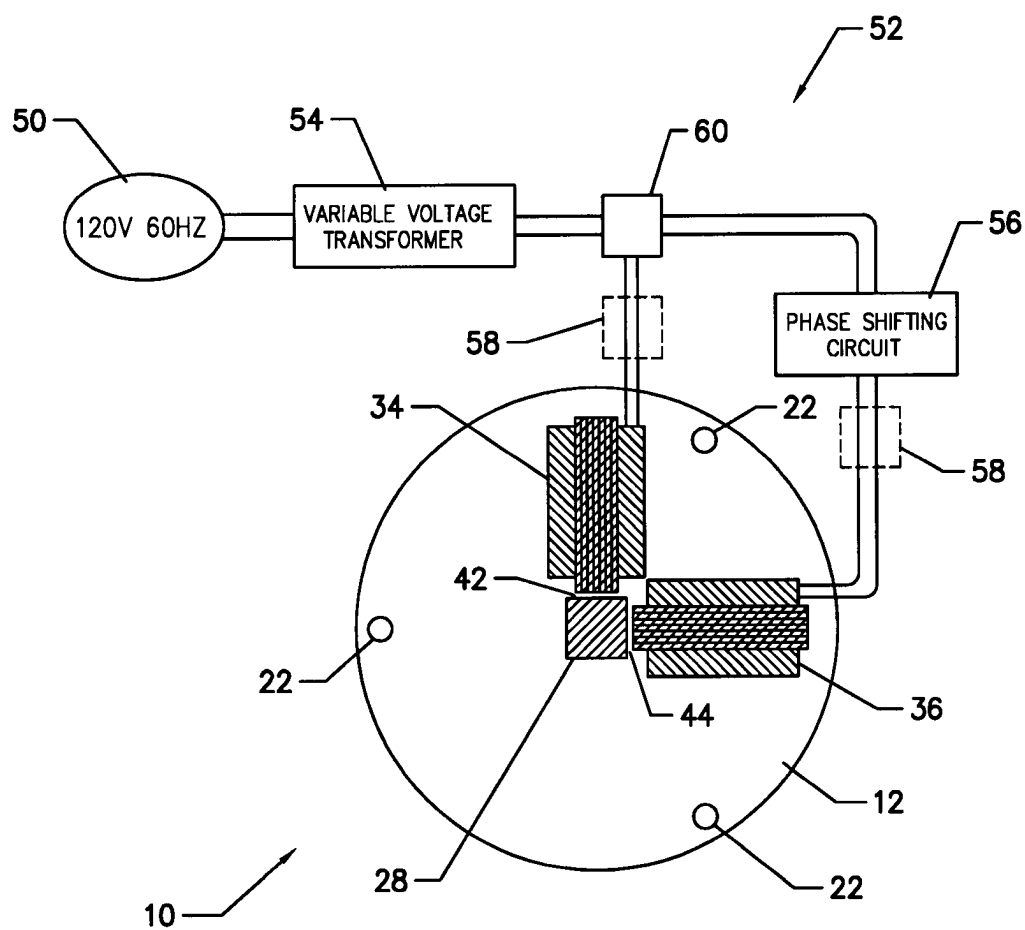

FIG. 5



FIG. 6

7/7

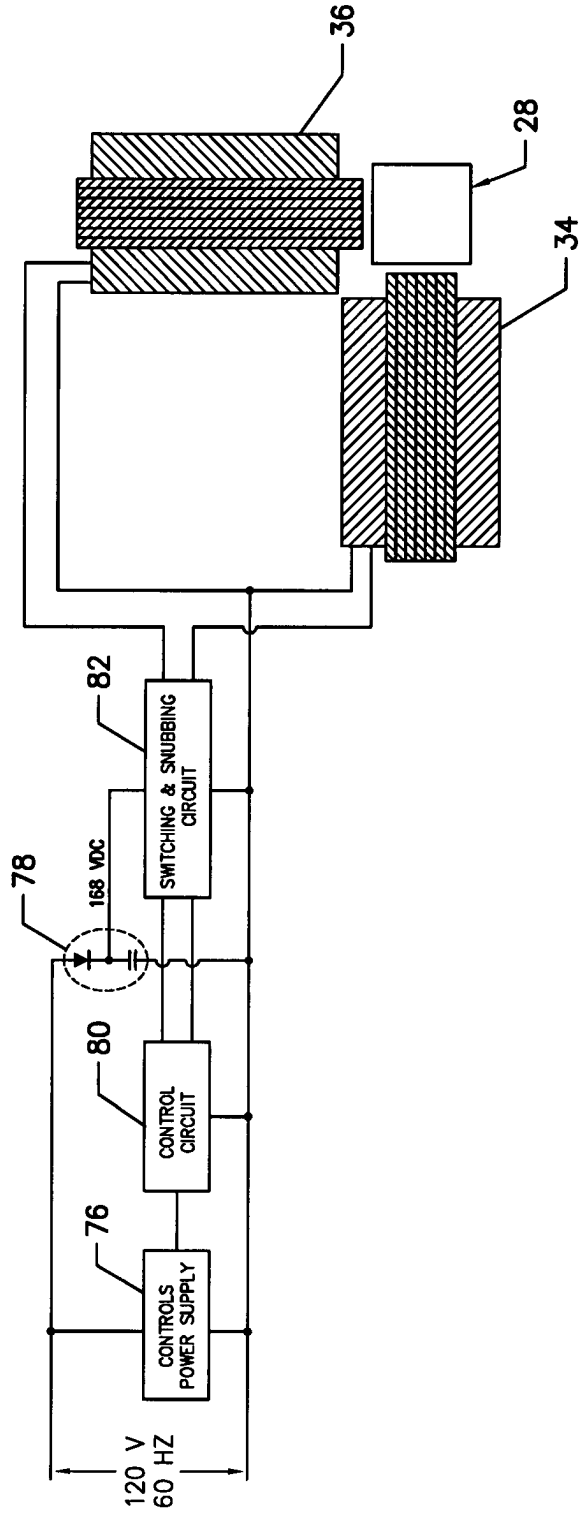

FIG. 7